



**PATIENT**

Samosa Rajbhandari

**SPECIES**

Canine

**BREED**

Retriever Mix

**SEX**

Male Neutered

**AGE**

11y

**WEIGHT**

55lbs

**INTERPRETED BY**

Maggie Machen Lamy,  
DVM, DACVIM  
(Cardiology)

**IMAGING PERFORMED BY**

**PRESENTING CLINICAL SIGNS**

History: Samosa was noted to have an arrhythmia in July when he saw an ophthalmologist for an eyelid mass removal. He is presently doing well at home with a good appetite and activity. He does tend to be sensitive to the heat---pant excessively, drools. Samosa does not have any current C/S/V/D/PU/PD  
Echo (MML 8/16/23): NSF

**HOLTER MONITOR FINDINGS AND RHYTHM ASSESSMENT**

Time analyzed	23:49h
Mean heart rate	69bpm
Maximum heart rate	180bpm
Minimum heart rate	39bpm
VPCs	0
APCs	0

Interpretation: Underlying normal sinus rhythm with appropriate rate variation (diary available). Max HR appears sinus in origin. Occasional pauses during sleep are considered normal. No arrhythmias observed.

Rhythm diagnosis: Normal sinus rhythm.

**RECOMMENDATIONS**

Unremarkable recording with no arrhythmias seen. If the abnormality is persistently auscultated in the future, and/or acute lethargy/syncope develop, follow up/reassessment is advised.

**IMAGES**



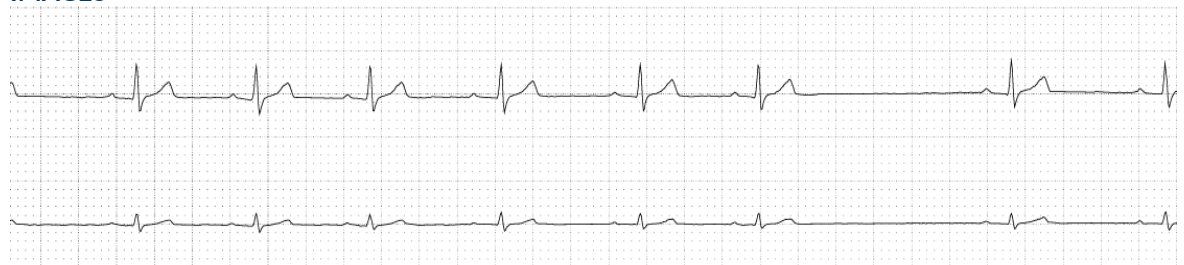

**HOSPITAL NAME**

Mass Veterinary Services

<b>11:23:29pm-1</b>	<b>Max. heart rate</b>														<b>HR = 180</b>			
	383	383	383	366	366	355	350	338	338	333	327	338	350	333	327	327	361	433

**REFERRING VET**

Dr. Masloski



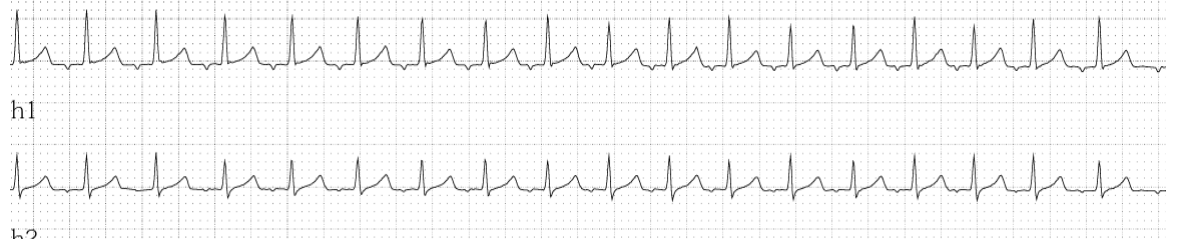

**INVOICE**

32386

**DATE**

8/16/23



**PATIENT**

Samosa Rajbhandari

The information and recommendations provided are based on the images presented by the referring veterinarian. No evaluation can be communicated regarding pathology that was not visible in the image/video clips provided.

**SPECIES**

Canine

Thank you for this referral. If the clinical or image interpretation does not parallel your findings or if I can be of any further assistance please contact me.

**BREED**

Retriever Mix

**Maggie Machen Lamy, DVM**  
Diplomate of the American College of Veterinary Internal Medicine (Cardiology)  
info@sonopath.com

**SEX**

Male Neutered

**AGE**

11y

**WEIGHT**

55lbs

**INTERPRETED BY**

Maggie Machen Lamy,  
DVM, DACVIM  
(Cardiology)

**IMAGING  
PERFORMED BY**

**HOSPITAL NAME**

Mass Veterinary  
Services

**REFERRING VET**

Dr. Masloski

**INVOICE**

32386

**DATE**

8/16/23